https://www.theabcjournal.com eISSN: 2582-8789



Immunohistochemistry as an important tool for exploring the insights of various aspects of gastro-intestinal tract

Ritesh Kumar Shukla¹ and N Venkat Appa Rao²*

^{1,2}Department of Zoology, St. Xavier's College, Ranchi, Jharkhand, India

ReceivedOctober 27, 2020RevisedDecember 15, 2020AcceptedDecember 16, 2020PublishedDecember 25, 2020



Copyright: © 2020 Ritesh Kumar Shukla & N Venkat Appa Rao. This is an open access article distributed under the terms of the **Creative Commons Attribution License**, which permits unrestricted use, distribution, and reproduction in any medium, provided the original author and source are credited. Abstract: The concepts in immunology and techniques in histology have come together in a novel way to create a pioneering discipline known as ImmunoHistoChemistry (IHC), to discover new ways in detecting cell and tissue antigens related to amino acids, proteins and infectious agents by using labeled antibodies. These amalgamation techniques are applied in the disciplines of endocrinology, entero-biology, neurobiology, pathology, tumor biology and pharmaceutical research as a diagnostic tool. The simultaneous advancements in the field of imaging techniques further assisted and widened the application of IHC in molecular studies, thereby facilitating the development of novel therapeutic strategies. This paper attempts to discuss the different aspects of gastrointestinal tract in relation to its cellular diversity, cellular differentiation, physiology and pathology, through the application of IHC methods.

Keywords: cell identification; cellular diversity; gastro-intestinal tract; immunohistochemistry

Abbreviations			
Ab:	Antibody	GIT:	Gastro-Intestinal Tract
AEC:	3-Amino-9-Ethylcarbazole Chromogen	GLP-1:	Glucagon–Like Peptide-1
Ag:	Antigen	GLUTs:	Glucose Transporters
AP:	Extra Avidin Peroxidase	GP2:	GlycoProtein 2
AQP:	Aquaporins	HRP:	HorseRadish Peroxidase
AR:	Antigen Retrieval	5-HT:	5-HydroxyTryptamine
B :	Biotin	IHC:	ImmunoHistoChemistry
BSA:	Bovine Serum Albumin	M cells:	Membranous / Microfold
CCK:	Cholecystokinin	MØ:	Macrophages
CNS:	Central Nervous System	Na GT:	Na ⁺ dependent Glucose Transporter
DAB:	3, 3'-DiAminoBenzidine	Ngn 3:	Neurogenin 3
DC:	Dentritic Cell	PAP:	Peroxidase AntiPeroxidase
G cells:	Gastrin cells	PBS:	Phosphate Buffer Saline
G IR:	Gastrin Immuno Reactive cells	PYY:	Peptide YY hormone
Gfi 1:	Growth factor independence 1	RT:	Room Temperature
GI hormones:	Gastro-Intestinal hormones	SGLT1:	Sodium-Glucose Linked Transporter 1
GIP:	Gastric Inhibitory Polypeptide	ZnT:	Zinc Transporte

1. Introduction

The development of any branch of science is profoundly influenced by the availability of novel techniques. One such technique, immunohistochemistry (IHC), has given a new dimension to the investigative methods in the field of biological studies. IHC is the method of identifying tissue constituents *in situ* through a specific antigen-antibody interaction, tagged by a visual label (Fig. 1).

In this method, the site of the antibody binding domain is identified either by directly labeling the antibody or using a



Dr. N Venkat Appa Rao Associate Professor, Department of Zoology, St. Xavier's College, Ranchi Jharkhand, India E-mail: venkatapparao@sxcran.org secondary labeling method [1]. It is a qualitative technique that can reveal even a very small quantity of antigen without quantification. considering absolute its The immunohistochemical procedure for the first time was performed by Coons et al. in 1941 and 1942, using a fluorescent antibody in the detection of bacteria in a tissue sample [2, 3]. Till the 1960s, fluorescent antibodies were used to detect the number of tissue antigens. However, the interference by tissue auto-fluorescence and fading of the fluorescent label compelled Tubbs et al. to pursue new methods [4]. Thereafter, the investigators tried to label antibodies by using metal-storage proteins, such as ferritin, as an electron dense antibody conjugate [5]. In the late 1960s, Nakano and Pierce succeeded in labeling an antibody with horseradish peroxidase (HRP), an inexpensive and readily available enzyme that could be detected by using a permanent substrate 3, 3'diaminobenzidine (DAB) [6].

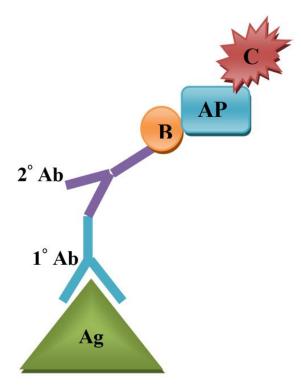

Figure 1: Steps of Immunohistochemistry. **Ag:** Target is antigen (protein targets); **1° Ab:** Primary antibody: Rabbit Polyclonal Antibody; **2° Ab:** Secondary antibody: Biotinylated Goat Anti-Rabbit Immunoglobulins; **B:** Biotin; **AP:** ExtrAvidin Peroxidase; **C:** Chromogen: 3-amino-9-ethylcarbazole (AEC), Colour generated: Reddish brown.

Later, in 1970, Sternberger et al. used an enzymatic histochemical method to detect the antigen by the peroxidase antiperoxidase (PAP) labeling method instead of HRP [7]. This PAP-DAB technique became the forerunner of enzyme-labeled methods [8]. In a further expansion of the labeling methods, e.g., colloidal gold, alkaline phosphatase and avidin-biotin complex were used to identify immunohistochemical reactions both at light and electron microscopy levels [9-11]. The wide applications of IHC have made it a versatile tool for molecular studies in endocrinology, gastroenterology, neurobiology, various diagnostic pathologies, pharmaceutical research and cancer research [12]. In 2002, Gown coined the modern term genomic immunohistochemistry due to its application in identifying the presence of genetic mutations and chromosomal alterations [13].

The present article is an attempt to record the application of IHC in understanding the various aspects of the gastrointestinal tract (GIT), especially the different mucosal cell population (including both endocrine and non-endocrine), cellular morphology and its physiology, gut sensing, braingut cross-talk, immunological roles of gut and the gut pathology. As the GIT is the first physiological state of the organism, it plays a vital role in the mechanical and enzymatic processing of the complex and non-diffusible foodstuffs to convert it into the simplest and most diffusible form. This physiological role of GIT provides the basic ingredients, not only for the process of cellular respiration but also for the survival/existence and perpetuation in the higher life forms. Therefore, the study of the different aspects of the gut becomes extremely important. Although both the histological and IHC methods have contributed to a great extent in understanding the gut, only IHC is more advanced and specific to even a very trace amount of antigen.

2. Methodology of IHC

IHC is a very simple and handy experiment that requires minimum infrastructure for its execution. This experiment requires instrumentations such as a simple microtome, incubator, basic glasswares and routine chemicals for processing the histological section, which can be easily procured (Table 1). The histological sections so obtained are subjected to IHC staining protocol (Fig. 2).

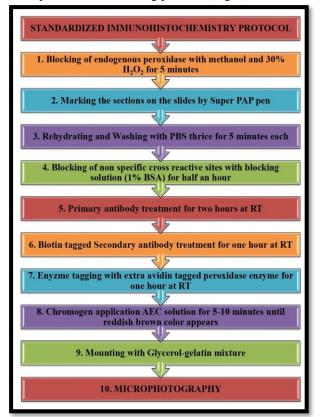

Figure 2: Steps of IHC. At every intermediate step between 5/6, 6/7, 7/8, and 8/9 washing is done with PBS twice each for 5 minutes of duration to remove non-specific bindings. PBS: Phosphate Buffer Saline, RT: Room Temperature.

Kim et al., in a review article, have elucidated the IHC protocols along with their pitfalls and tips [14]. Prior to IHC staining, Antigen Retrieval (AR) step is to be carried out, since in the formaldehyde-based tissue fixation process where the formaldehyde cross-links and masks the epitope of the desired antigen (protein) in the tissue, by forming the methylene bridges [15-18]. The key feature of AR, also called epitope retrieval, relies upon the treatment of sections with heat in an appropriate buffer [19]. Therefore, before executing the IHC steps, it becomes necessary to unmask the epitope and break the cross-links to get better immunoreactivity and reduce the background staining. The IHC staining requires another set of chemicals like primary antibodies (specific to the tissue antigen under investigation), enzyme-labeled second antibody and corresponding chromogenic substrate.

INSTRUMENTS	LABWARE	CHEMICALS	
1. Simple Microtome/ Cryostat	1. Super PAP pen	1. Primary Antibody (Rabbit polyclonal Antibody against	
Microtome	liquid blocker	tissue Antigen which has to identified)	
2. Deep Freezer of -20 °C	2. Micropipettes	2. Secondary Antibody conjugate: EXTRA 3 KIT.	
3. Motorized Analytical Balance.	3. Microcentrifuge	Biotinylated Goat anti-rabbit IgG+ Avidin peroxidase	
4. Digital pH meter	tube	3. Chromogen: ACE 101 KIT	
5. Cyclomixer/ Vortex shaker	4. Humidity chamber	For the preparation of the Blocking solution:	
6. Serological water bath	5. Glasswares	4. Bovine Serum Albumin	
7. Spreading table		5. Triton X100	
8. Olympus Photomicroscope		For the preparation of Phosphate Buffer Saline:	
with a digital camera attachment		6. Sodium dihydrogen phosphate NaH ₂ PO ₄ .2H ₂ O	
		(monobasic)	
		7. Di-sodium hydrogen phosphate anhydrous AR,	
		Na ₂ HPO ₄ (dibasic)	
		8. Sodium chloride AR	
		9. NaOH pellets	
		For the preparation of Antigen Retrieval Buffer:	
		10. Tri-sodium citrate	
		11. Tween 20	
		For the preparation of endogeneous peroxidase	
		blocker:	
		12. 30% Hydrogen peroxide	
		13. Methanol Extra pure	
		For the preparation of Fixatives:	
		14. Picric acid	
		15. Formaldehyde/Paraformaldehyde	
		16. Glacial acetic acid	
		Other Chemicals for obtaining histological tissue	
		sections:	
		17. Paraffin wax	
		18. 2-phenoxy ethanol (a water-soluble anesthesia)	
		19. Chloroform	
		20. Egg Albumin	
		21. Acetone	
		22. Benzene	
		23. Xylene	
		24. Absolute Ethyl alcohol	
		25. Glycerol	
		26. Gelatin	
		27. Sodium azide	

The storage of antibodies is most important since it needs a deep freezer (-20 °C to -80 °C) with a constant power supply. The beauty of the IHC study is that the antibodies act at low dilution; hence these are required in a very small quantity for the reaction. Therefore, the researchers perform a dilution test in order to determine at which optimum dilution (titer) the primary antibody exhibits the best immunoreactivity [20]. Hofman et al., in their investigation, have given a detailed procedure for determining the optimal staining and highlighted the importance of titrating antibodies for IHC [21]. Another requirement is a photomicroscope with a digital camera attachment for recording the visual color reactions. Therefore, with minimum laboratory facilities, valuable IHC studies can be performed and a wealth of cellular and molecular information can be easily obtained. For the authenticity of any experimental procedure, the control setup is extremely vital; hence in IHC also, the use of proper controls

eliminates false positive and false negative results [22]. In performing the control experiment, two different types of procedures can be followed in IHC:

- a) Omission control: In this type of control, the omission of either the primary or secondary antibody from the protocol results in no immunoreactions, thereby no observation of any visual color.
- b) Pre-adsorption control: This control ensures antibody specificity by demonstrating whether an antibody is binding specifically to the protein of interest or not.

Here the primary antibody solution is pre-incubated with immunizing antigen prior to its application to the tissue section; this results in non-binding with the tissue antigens as the primary antibody's paratopes are already occupied with the immunizing antigen. Therefore, no color development is recorded [23]. In the IHC procedure, the important steps like the application of reagents, incubation and periodic rinsing are carried out manually and carefully, which is tedious work; therefore, the researchers felt a need for automation in IHC to obtain faster results [24]. The current advanced technology provided an automated IHC technique, which guarantees constant, quicker and high-quality labeling in immunostaining steps, but too much dependency on automated IHC has definitely accelerated the IHC research [25, 26].

3. Application of IHC in the identification of different cell types of gastro-enteric epithelium

The entire mucosal epithelium of the alimentary canal comprises several cell types, including both non-endocrine and endocrine cell types. These endocrine cells form only 1% of the total cell population of the enteric epithelium [27]. The non-endocrine cell population includes various enzyme secreting cells, goblet cells, absorptive cells and antigen trapping immune cells or 'M' cells. Each of the differentiated cell types expresses specific/unique 'cell-specific proteins', which can be labeled by IHC (Table 2). Thereby through IHC, all the different cell types, morphology, location, regional distribution and population density have been traced out by different researchers at different times; however, there is still scope to work in this area.

4. IHC studies of gut endocrine cells

GIT is considered the largest endocrine organ, in which its mucosal epithelium consists of a region-specific highly dispersive and diffused distribution of endocrine cells [28]. Each specific gut endocrine cell secretes specific hormones, against which enzyme-labeled antibodies can be generated. The sections of a specific region of the gut are exposed to the enzyme-labeled antibodies, followed by the application of chromogenic substrate, which upon catalysis yields particular color. Positive IHC results reveal a wealth of information regarding the presence, distribution, morphology and physiological status of these endocrine cells. Researchers throughout the world have performed IHC studies of varied gut endocrine cells in different animal models [29-33].

4.1 Morphology of gut endocrine cells

Two major morphotypes of gut endocrine cells, 'Open' type and 'Closed' type, have been reported by Fujita and Kobayashi in 1974 and 1977 [49, 50]. The IHC studies have contributed enormously to a better understanding of the morpho-physiological aspects of both the open and closed type of gut endocrine cells. The open type of gut endocrine cells appears to be a bottleneck shape with a prolonged apical microvillus facing the intestinal lumen. The closed type of cells is of varied shapes, including round, oval, prismatic and amoeboid in appearance.

Table 2: Studies showing the applications of IHC method in identification of different cell types of gastro-enteric epithelium

Cell types in gastro-enteric epithelium	IHC study undertaken: Facts revealed	References
1. Gastro-entero endocrinocytes/Gut endocrine cells	Identification and localization of gut endocrine cells in different animals.	[29-33]
	Studying the morphological features of gut endocrine cells and their classification into 'Open' and 'Closed' types.	[34, 35]
	IHC studies demonstrating the role of gut endocrine cells in sensing the gut luminal contents through the gustducin signaling pathway.	[36]
	Role of gut endocrine cells in endocrine, paracrine and lumenocrine signalling.	[37]
	Neo-role/ Role of GI hormone in extra-gut tissues. IHC revealed that Ghrelin receptors present in the reproductive tract, thus having an additional role in reproduction.	[38]
	Double immune-histochemical staining reveals the co- localization of more than one GI hormone in a single gut endocrine cell, thus suggesting multiple roles of a single cell.	[39-42]
	IHC studies help trace the development and differentiation of gut endocrine cells from stem cells via the notch signaling pathway.	[43]
2. Non-endocrine cells involved in the secretory and absorptive function	IHC methods help to localize Sodium-Glucose Transporters, Aquaporins, Hexose Transporters etc., in these cells.	[44-46]
3. 'M' cells in the inner lining of GIT	IHC studies have revealed many potential markers in human 'M' cells.	[47, 48]

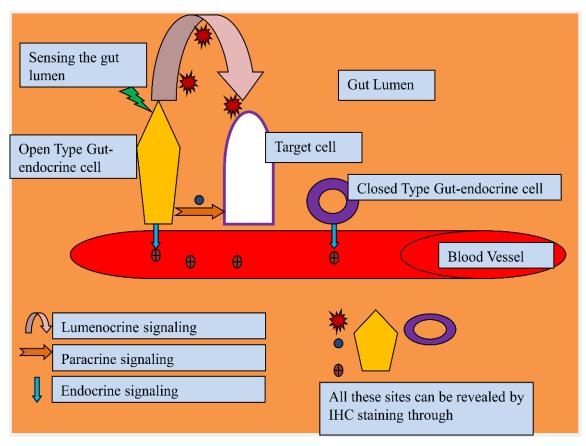

Figure 3: Use of IHC staining in the identification and localization of closed and open type of gut endocrine cells and in tracing the signaling pathway of the gut hormones (hypothetical representation).

These cells are restricted to the basal membrane and do not reach the lumen of the gut and also lack microvilli, and do not come in close contact with the gut lumen [34, 51-53]. Shukla *et al.*, on the basis of the immunohistochemical response, under the light microscope, have identified a third distinct form of Gastrin Immuno Reactive cells (G IR) in the stomach and duodenal regions of *Euphlyctis cyanophlyctis* [35]. The third one has protoplasmic extensions in variable directions, some in the vicinity of gastric glands while others towards the lumen, called a transitional type.

4.2 Regulatory-physiology of gut endocrine cells

4.2.1 Chemo-sensing role of gut endocrine cells

The gut endocrine cells, particularly the open type, have also been involved in the sensing of the gut luminal contents (glucose, amino acids, fatty acids, calcium etc.), through their narrow apical tube extending up to the lumen of the gut. Psichas *et al.*, in their immunohistochemical observations, have reported that upon sensing the gut nutrients, they get stimulated to exhibit hormonal secretory activity at their baso-lateral domain [54].

IHC images of gut endocrine cells reveal the sensory role of the gut epithelium. Sternini *et al.* have described the enteroendocrine cells as the site of 'taste' and 'luminal sensor' in the gastrointestinal chemosensing, as both open and closed type of enteroendocrine cells exhibits α gustducin receptor immunoreactivity in their apical domain, which is provided with protrusions [27]. It is believed that these cells sense the luminal contents and accordingly respond [36, 55-59].

Endocrine, paracrine and lumenocrine signaling

The so-called gastro-intestinal hormones released by the gut endocrine cells are involved in varied signaling pathways (Fig. 3). The chemical messengers/modulators are not only released into the blood, but they are also released into the lumen of the gut. Therefore, a variety of signal transduction mechanisms can be observed by these molecules and act as a normal traditional hormone. The molecules released in extracellular regions may target the nearby cells in paracrine manner. While others released into the lumen, target the adjacent cells from the luminal surface. IHC studies help in elucidating these signaling pathways. Rao and Shukla have observed luminal gastrin immunereactivity between the two adjacent villi in the posterior segment of the intestine in a hill-stream fish Lepidocephalus guntea during their immunocytochemical study [37]. This case is an example of the lumenocrine pathway of signaling quite commonly observed in the gastro-intestinal hormones.

4.2.2 New roles of GI hormones

IHC is used as a tool for detecting the location and distribution of receptors of GI hormones. Thus, researches have revealed new roles of GI hormones. Ghrelin, a gut hormone involved in the neuroendocrine and metabolic responses to hunger, is now also known to be an important regulator of reproductive functions. Miller *et al.* have provided immunohistochemical evidence for an endocrine

and paracrine role of Ghrelin in the reproductive tissues of sheep [38]. They have localized Ghrelin and its receptors in various tissues of the reproductive tract collected from adult and fetal sheep.

4.2.3 Multiple roles of single enteroendocrine cell

Immunohistochemical analysis in mouse duodenum revealed the co-localization of CCK with secretin, GIP, GLP-1, neurotensin and PYY [39]. Sykaras *et al.* have reported that male mice's duodenal CCK cells express multiple hormones, including Ghrelin [40]. Many enteroendocrine have overlapping roles with the hormones with which they are co-expressed; for example, secretin and 5-HT both promotes bicarbonate release, thus acting synergistically, whereas other co-expressed hormones have antagonistic effects, such as Nesfatin promoting satiety and Ghrelin inducing hunger [41, 42].

Hence, IHC is useful in determining the correlation between two different hormones, although co-localized in a single cell. enteroendocrine In double IHC protocol, immunostaining of one hormone with its antibody, followed by applying a chromogen system that will generate an immune-reaction product, which is reddishbrown in color. This is then followed by the second sequence, in which the second antibody may be used to reveal a different hormone that may be detected using a different chromogen system that will give the blue color. The contrast between reddish-brown and blue color permits the visualization of two different hormones concurrently in the same section. Such a method is referred to as doublestaining immunohistochemistry, which is quite useful in colocalisation studies [60, 61].

Role of IHC in studying the differentiation of gut endocrine cells

The entire enteric epithelial cells are periodically renewed. The old cells die out and get replaced by new ones that differentiate from the stem cell population of the enteric epithelium itself. These stem cells differentiate into the endocrine and non-endocrine population of cells [62].

Notch signaling

Notch signaling plays a vital role in this differentiation process [63, 64]. This signaling pathway mediates lateral inhibition between adjacent cells, preventing neighboring cells from adopting the same fate [65]. Therefore, two entero-endocrine cells never present adjacent to each other in the gastro-intestinal tract [66]. Shroyer *et al.*, through double immunostaining analysis, have shown that Gfi 1 expression is restricted to enteroendocrine lineages and also found that the differentiation of gut endocrine cells requires the sequential expression of Math 1, followed by Gfi or Ngn 3 transcription factors [43].

5. IHC study assists in exploring the Gut-Brain axis cross-talk

The relationship between the brain and the gut represents an important area of investigation in neuro-gastroenterology. Enteroendocrine cells play a vital role in gut-brain communication. These cells sense the luminal contents and then release the signaling molecules in the form of hormones, targeting the neighboring cells and neuronal

pathways that transmit messages to the brain [67]. Thus, in the brain, there is the constant input of stimuli/signals from the GI tract, which thereafter initiates the appropriate integrated response to the target cells in the GI tract [68]. In support of this, the action of gut hormones, namely CCK, PYY, GLP-1, etc., on vagal afferent neurons is recognized as an early step in controlling nutrient delivery to the intestine by regulating food intake and gastric emptying [69]. In their separate IHC studies, Rehfeld and Dockray have revealed the presence of CCK (a gut hormone) in brain tissues, thus further elucidating the gut-brain connection [70, 71]. Furthermore, Innis and Snyder have demonstrated the presence of CCK receptors in the CNS neurons, which suggests a cross-talk between gut-brain function [72].

6. IHC helps in understanding the functioning of nonendocrine cells of the gastro-intestinal tract

The non-endocrine cells of different gastrointestinal epithelium regions are functionally differentiated cells that perform specific roles related either to the secretory or to the absorptive functions. The membrane characterization of these cells reveals their functional significance. Labeled antibodies were developed against each specific membrane protein used in IHC for tracing the functionally diverse gastro-intestinal cells [44-46, 73-75].

6.1 Na⁺ Glucose Transporter

Takata *et al.* had performed Immunohistochemical localization of Na⁺ dependent glucose transporter (Na GT) in rat jejunum [44]. Their studies revealed high Na GT positive staining reactions in the apical domain of the intestinal absorptive cells and little Na GT positive staining at the baso-lateral domain. While goblet cells of intestinal epithelium recorded negative Na GT staining.

6.2 Aquaporins and sodium transporters

Zhang *et al.*, through the IHC staining methods, recorded a high-level localization of aquaporins (AQP1, AQP3 & AQP4), epithelium sodium channel and Na⁺-K⁺ ATPase in the colon region of desert hare, *Lepus yarkandensis* [45]. These results indicate the highest amount of water reabsorption and fecal dehydration, which are the means of adaptation in xeric conditions. Thus, IHC studies are helpful in elucidating the role of membrane aquaporins and sodium transporters of the gut in xeric adaptations.

6.3 Hexose Transporters

Like those of different types of GLUTs in the absorptive cells of the gastro-intestinal tract, hexose transporters play a vital role in the absorption of dietary monosaccharides across the intestinal epithelium. Merigo *et al.*, through their immunohistochemical studies, have established expression of GLUT2, SGLT1, and GLUT5 in short epithelial portions of the large intestinal mucosa of humans [46].

6.4 Zinc Transporters

Zinc is an essential trace element functioning as a cofactor in many metallo-enzymes and also as a structural element in many proteins, including zinc finger motifs. Therefore, the absorption of this small, hydrophilic and charged metal ion is essential and requires a specific membrane transporter protein for its absorption in the GIT. Yu *et al.*, by using

labeled antibodies in their immunohistochemical studies, have reported the expression pattern and localization of ZnT in the different regions of mouse gastrointestinal epithelium [73].

6.5 Transferrin Receptors

Transferrin receptors present in the apical domain of gut epithelial cells play an important role in the uptake of dietary iron bound to transferrin. Kolachala *et al.* and Anderson *et al.* have demonstrated the presence of transferrin receptors in the rat intestinal epithelium through immunohistochemical methods [74, 75].

7. Immunological functions of the gut epithelium, as revealed by IHC studies

Gut mucosa is one of the first lines of defense against foodborne and waterborne pathogens. The enteric epithelium harbors specialized 'M' Cells ('M' 'membranous' / 'microfold'). These intestinal mucosal cells exhibit distinctive morphological features. Firstly, the apical domain of its plasma membrane possesses a brush border with short microvilli and reduced expression of brush border associated membrane proteins. Second, the pockets/indentations, domain contains baso-lateral colonized by 'B' and 'T' lymphocytes [76-78]. These cells function as antigen trapping cells, transporting them across the intestinal epithelium through the process of transcytosis and finally exposing them to the lymphocyte population in the pocket region (Fig. 4). 'M' cells are known to differentially express specific genes encoding for transmembrane proteins, which act as capture receptors for trapping the antigens like claudin-4, glycoprotein 2 etc. These specific proteins are identified through immunohistochemical methods [79].

Wong *et al.* have carried out an immunohistochemical study of 'M' cells and reviewed the potential markers in their identification and physiological roles [47]. Renfeng *et al.* have used labeled antibodies against one of the potential markers (cytokeratin 18) of 'M' cells to perform immunohistochemical studies for the identification and morphological characterization of these cells in newborn piglets [48]. They compared these results with that of adults and gave information about the age-related development and growth of 'M' cells.

8. Application of IHC studies in the study of Gut pathology

The life of every individual is subjected to disease conditions at one or the other time. The pathological changes brought about in the diseased state widely include inflammatory (due to bacterial and viral infection), metaplastic/tumors, autoimmune, metabolic, degenerative, developmental and genetic impairment as well [80-82].

These pathological changes can be associated with any of the organ systems. During diseased conditions, the biological tissues express different proteins as compared to their healthy counterparts. These differently expressed proteins act as biomarkers, against which antibodies are produced. These antibodies can be used in the diagnostic IHC studies, which reveal vast molecular information about the pathological changes. These results help the researchers to explore appropriate and innovative therapeutic means to counter the pathological conditions. IHC plays an increasingly important role in gastrointestinal pathology practice, particularly in neoplastic disorders; it is used to confirm the diagnosis, identify prognostic/predictive features, and screen for an underlying genetic syndrome [83]. There is an immense contribution of IHC in the field

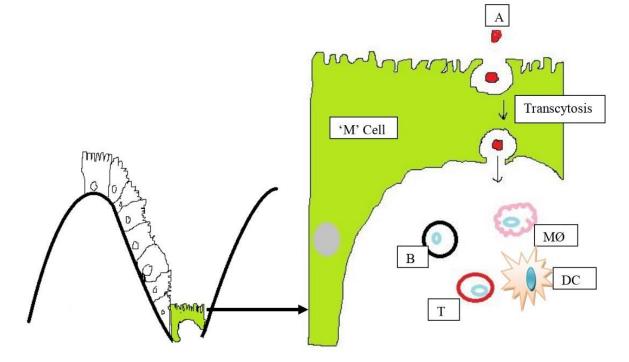

Figure 4: Model representing the localization and functional characterization of 'M' cells in the gut epithelial lining by using the labeled antibodies against potential 'M' cells markers like cytokeratin 18, GP2 and claudin-4 etc. (A= antigen, B= 'B' Lymphocyte, T= 'T' Lymphocytes, M \emptyset = Macrophages, DC= Dentritic cells)

of pathological anatomy, so it is considered the brown revolution of the histopathology laboratory because the most commonly used chromogen DAB yields brown color IHC images [84].

9. Concluding Remarks

The success of IHC is coupled with the advances in imaging tools. The co-evolution of both the techniques brought about a better understanding of the different aspects of Gut Biology; this, in turn, is useful in finding new therapeutic measures in resolving gut-associated pathologies. Designing new nutrient feeds for farm animals and fishes can be made, which will promote more fish growth and farm products to fulfill the ever-increasing demand for a nutritive and cheap source of protein food for the human population.

Declarations

Author Contribution

Both the authors have equally contributed in conceptualizing, literature reviewing, manuscript drafting, revising, and submission. N Venkat Appa Rao has critically evaluated the draft.

Funding

Not applicable

Acknowledgment

The present authors are grateful to Dr. Achal Sinha of Department of English, St. Xavier's College, Ranchi, for his assistance as an English language expert in the preparation of the manuscript.

Conflict of Interest

The authors declare that there is no conflict of interest.

References

- [1] Jackson P, Blythe D (2008). Immunohistochemical techniques. In: John DB, Marilyn G (Eds). *Theory and practice of immunohistochemical techniques*; London, Churchill Livingstone:433-472.
- [2] Coons AH, Creech HJ, Jones RN (1941). Immunological properties of an antibody containing a fluorescent group. *Proc Soc Exp Biol*; 47(2):200-202. https://doi.org/10.3181/00379727-47-13084P
- [3] Coons AH, Creech HJ, Jones RN (1942). The demonstration of pneumococcal antigen in tissues by the use of a fluorescent antibody. *J Immunol*; 45:159-170.
- [4] Tubbs R, Gephardt G, Petras R (1986). Atlas of Immunohistochemistry. Chicago, Ill: ASCP Press; p. 1-2.
- [5] Singer SJ (1959). Preparation of an electron-dense antibody conjugate. *Nature*; 183(4674):1523-1524. https://doi.org/10.1038/1831523a0
- [6] Nakano PK, Pierce GB (1966). Enzyme-labeled antibodies: preparation and localization of antigens. *J Histocytochem*; 16:929-931. https://doi.org/10.1177/14.12.929
- [7] Sternberger IA, Hardy PH, Cuculis JJ (1970). The unlabeled antibody method of immunohistochemistry: preparation and properties of soluble antigen-antibody complex (horseradish

peroxidase-antihorseradish peroxidase) and its use in identification of spirochetes. *J Histochem Cytochem*; 18:315-333. https://doi.org/10.1177/18.5.315

- [8] Macrea ER (1999). Immunohistochemistry: Roots and Review. *Laboratory Medicine*; 30(12):787-790. https://doi.org/10.1093/labmed/30.12.787
- [9] Faulk WP, Taylor GM (1971). An immunocolloid method for the electron microscope. *Immunocytochemistry*; 8:1081-1083. http://doi.org/10.1016/0019-2791(71)90496-4
- [10] Mason DY, Sammons R (1978). Alkaline phosphatase and peroxidase for double immunoenzymatic labeling of cellular constituents. *J Clin Pathol*; 31:454-460. https://doi.org/10.1136/jcp.31.5.454.
- Hsu SM, Raine L (1981). Protein A, avidin, and biotin in immunohistochemistry. J Histochem Cytochem; 29(11):1349-1353. https://doi.org/10.1177/29.11.6172466
- [12] Rahman S, Leong ASY (1991). Diagnostic Immunohistochemistry: current applications and future directions. *Malaysian J Pathol*; 13(1):17-28.
- [13] Gown AM (2002). Genomic immunohistochemistry: a new era in diagnostic immunohistochemistry. Curr Diagnos Pathol; 8:193-200. https://doi.org/10.1054/cdip.2002.0116
- [14] Kim SW, Roh J, Park CS (2016). Immunohistochemistry for Pathologists: Protocols, Pitfalls, and Tips. J Pathol Transl Med; 50(6):411-418. https://doi.org/10.4132/jptm.2016.08.08
- [15] Scalia CR, Boi G, Bolognesi MM, Riva L, Manzoni M, DeSmedt L, et al (2017). Antigen Masking During Fixation and Embedding, Dissected. J Histochem Cytochem; 65(1):5-20. https://doi.org/10.1369/0022155416673995
- [16] Norton AJ, Jordan S, Yeomans P (1994). Brief, high-temperature heat denaturation (pressure cooking): A simple and effective method of antigen retrieval for routinely processed tissues. *J Pathol*; 173:371-379. https://doi.org/10.1002/path.1711730413
- [17] Cattoretti G, Pileri S, Parravicini C, Becker MH, Poggi S, Bifulco C, et al (1993). Antigen unmasking on formalin-fixed, paraffin-embedded tissue sections. *J Pathol*; 171(2):83-98. https://doi.org/10.1002/path.1711710205
- [18] Shi SR, Key ME, Kalra KL (1991). Antigen retrieval in formalin-fixed, paraffin-embedded tissues: an enhancement method for immunohistochemical staining based on microwave oven heating of tissue sections. J Histochem Cytochem; 39(6):741-748. https://doi.org/10.1177/39.6.1709656
- [19] Robinson JM, Toshihiro T (2002). Antigen retrieval on ultrathin cryosections. *Acta Histochemica et Cytochemica*; 35(5):375-381.

- [20] Jackson P (2007). Quality assurance in immunochemistry. In: Renshaw S (Ed). *Immunohistochemistry Methods*. Oxfordshire, Express Scion Publishing Limited UK: p. 206-237.
- [21] Hoffman GE, Murphy KJ, Sita LV (2016). The Importance of Titrating Antibodies for Immunocytochemical Methods. *Curr Protoc Neurosci*; 76:2.12.1-2.12.37. https://doi.org/10.1002/cpns.1
- [22] Hewitt SM, Baskin DG, Frevert CW, Stahl WL, Rosa-Molinar E (2014). Controls for immunohistochemistry: the Histochemical Society's standards of practice for validation of immunohistochemical assays. J Histochem Cytochem; 62(10):693-697. https://doi.org/10.1369/0022155414545224
- [23] Ivell R, Teerds K, Hoffman GE (2014). Proper Application of Antibodies for Immunohistochemical Detection: Antibody Crimes and How to Prevent Them. *Endocrinol*; 155 (3):676–687. https://doi.org/10.1210/en.2013-1971
- [24] Moreau A, Le NT, Joubert M, Truchaud A, Laboisse C (1988). Approach to automation in immunohistochemistry. *Clin Chim Acta*; 278(2):177-184. https://doi.org/10.1016/s0009-8981(98)00145-4
- [25] Jeffrey WP (2014). Overview of Automated Immunohistochemistry. Arch Pathol Lab Med; 138 (12):1578–1582. https://doi.org/10.5858/arpa.2014-0083-RA
- [26] Schenck E (2007). Automated immunochemistry. In: Renshaw S (Ed). Immunohistochemistry Methods. Oxfordshire, Express Scion Publishing Limited UK: p. 240-248.
- [27] Sternini C, Anselmi L, Rozengurt E (2008). Enteroendocrine cells: a site of "taste" in the gastrointestinal chemosensing. *Cur Opin in Endocri Diabete Obesity*; 15(1):73-78.
- [28] Ahlman H, Nilsson (2001). The gut as the largest endocrine organ in the body. *Ann Oncol*; 12 Suppl 2:S63-S68.
- [29] Hiramatsu K (2020). Chicken Intestinal L Cells and Glucagon-like Peptide-1 Secretion. J Poult Sci; 57:1-6. https://doi.org/10.2141/jpsa.0190003
- [30] Kaptaner B (2019). Immunohistochemical distribution of insulin-, glucagon- and somatostatin-containing cells in the pancreas of Lake Van fish (*Alburnus tarichi* Güldenstädt, 1814) (Cyprinidae). *Eur J Histochem*; 63(1):2999. https://doi.org/10.4081/ejh.2019.2999
- [31] Türk S, Çınar K, Öztop M (2019). Distribution and relative frequency of immunohistochemically detected endocrine cells in the stomach of New Zealand White rabbit (*Oryctolagus cuniculus*). *Iran J Vet Res*; 20(1):39-45.

- [32] Firmiano EMS, Cardoso NN, Sales A, Santos MAJ, Mendes ALS, Nascimento AA (2017). Immunohistochemical study of the six types of endocrine cells in the enteropancreatic system of the lizard *Tropidurustorquatus* (Squamata: Tropiduridae). *Euro Zoolog J*; 84(1):266-276. https://doi.org/10.1080/24750263.2017.1330429
- [33] Shukla RK, Rao NVA (2012). A comparative study of cryo and paraffin sections in localizing gastrin cells (G-Cells) in the stomach of *Rana cyanophlyctis* (Schneider), using immunocytochemical technique. *The Bioscan*; 7(1):149-152.
- [34] Ku SK, Lee HS, Lee JH (2004). An immunohistochemical study of gastrointestinal endocrine cells in the BALB/c mouse. *Anat Histol Embryol*; 33(1):42-48. https://doi.org/10.1111/j.1439-0264.2004.00508.x
- [35] Shukla RK, Chakraborty B, Rao NVA, Ahmad MF (2015). Immunohistochemical Localization of Gastrin Cells (G-Cells) in the Alimentary Canal of a Skipper Frog, *Euphlyctis cyanophlyctis*, Schiedner, (Anura; Ranidae). *Proc Zoolog Soc*; 68(1):45-51. http://doi.org/10.1007/s12595-013-0092-1
- [36] Mazzoni M, Bombardi C, Vallorani C, Sirri F, Giorgio RD, Caio G, et al (2016). Distribution of αtransducin and α-gustducin immunoreactive cells in the chicken (*Gallus domesticus*) gastrointestinal tract. *Poult Sci*; 95(7):1624-1630. https://doi.org/10.3382/ps/pew057
- [37] Rao NVA, Shukla RK (2013). Distribution of Gastrin Immune Reactive Cells in the Alimentary Canal of а Stomachless Hill Stream Loach, *Lepidocephalus* guntea (Hamilton): An Immuno - Histochemical Study. Proc Natl Acad Sci, India Biolog; 83(4):603-607. Sec B: https://doi.org/10.1007/s40011-013-0163-0
- [38] Miller DW, Harrison JL, Brown YA, Doyle U, Lindsay A, Adam CL, et al (2005). Immunohistochemical evidence for an endocrine/paracrine role for ghrelin in the reproductive tissues of sheep. *Reprod Biol Endocrinol*; 3:60. https://doi.org/10.1186/1477-7827-3-60
- [39] Egerod KL, Engelstoft MS, Grunddal KV, Nøhr MK, Secher A, Sakata I, et al (2012). A Major Lineage of Enteroendocrine Cells Coexpress CCK, Secretin, GIP, GLP-1, PYY, and Neurotensin but Not Somatostatin. *Endocrinology*; 153(12):5782– 5795. https://doi.org/10.1210/en.2012-1595
- [40] Sykaras AG, Demenis C, Cheng L, Pisitkun T, Mclaughlin JT, Fenton RA, et al (2014). Duodenal CCK Cells from Male Mice Express Multiple Hormones Including Ghrelin. *Endocrinology*; 155(9):3339–3351. https://doi.org/10.1210/en.2013-2165
- [41] Säfsten B, Sjöblom M, Flemström G (2006). Serotonin increases protective duodenal bicarbonate secretion via enteric ganglia and a 5-HT₄-dependent

pathway. *Scand J Gastroenterol*; 41:1279-1289. https://doi.org/10.1080/00365520600641480

- [42] Stengel A, Taché Y (2012). Gastric peptides and their regulation of hunger and satiety. *Curr Gastroenterol Rep*; 14(6):480-488. https://doi.org/10.1007/s11894-012-0291-3
- [43] Shroyer NF, Wallis D, Venken KJ, Bellen HJ, Zoghbi HY (2005). Gfi functions downstream of Math 1 to control intestinal secretory cell subtype allocation and differentiation. *Genes Dev*; 19:2412-2417. https://doi.org/10.1101/gad.1353905
- [44] Takata K, Kasahara T, Kasahara M, Ezaki O, Hirano H (1992). Immunohistochemical localization of Na (+)-dependent glucose transporter in rat jejunum. *Cell Tissue Res*; 267(1):3-9. https://doi.org/10.1007/BF00318685
- [45] Zhang J, Shuwei Li, Fang D, Bhueliqihan B, Weijiang Y, Guoquan L (2019). Distribution of aquaporins and sodium transporters in the gastrointestinal tract of a desert hare, *Lepus* yarkandensis. Scientific Reports; 9:16639.
- [46] Merigo F, Brandolese A, Facchin S, Missaggia S, Bernardi P, Boschi F, et al (2018). Glucose transporter expression in the human colon. *World J Gastroenterol*; 24(7):775-793. https://doi.org/10.3748/wjg.v24.i7.775
- [47] Wong NACS, Herriot M, Rae F (2003). An immunohistochemical study and review of potential markers of human intestinal M cells. *European J Histochem*; 47(2):143-150. https://doi.org/10.4081/820
- [48] Renfeng L, Xiangqin T, Songlin Q, Yanyan Y, Enmin Z, Gaiping Z, et al (2015). Morphological and Immunohistochemical Identification of Villous M Cells in the Small Intestine of Newborn Piglets. *Internat J Morphol*; 33(4):1261-1268. https://doi.org/10.4067/S0717-95022015000400011
- [49] Fujita T, Kobayashi S (1974). The cells and hormones of the GEP endocrine system. In: Fujita T (Ed). *Gastro-entero-pancreatic endocrine system:* A cell biological approach. Baltimore, MA: Williams and Wilkins Maryland: p. 1-16.
- [50] Fujita T, Kobayashi S (1977). Structure and function of gut endocrine cells. *Int Rev Cytol*; (6):187-233.
- [51] Gribble FM, Reimann F (2016). Enteroendocrine Cells: Chemosensors in the Intestinal Epithelium. Annu Rev Physiol; 78:277-299. https://doi.org/10.1146/annurev-physiol-021115-105439
- [52] Yukari D, Masayasu K, Hiroshi H, Akira S, Muhtashan SM, Tatsuo S, et al (2000). Ghrelin, a Novel Growth Hormone-Releasing Acylated Peptide, Is Synthesized in a Distinct Endocrine Cell Type in the Gastrointestinal Tracts of Rats and

Humans. *Endocrinology*; 141(11):4255–4261. https://doi.org/10.1210/endo.141.11.7757

- [53] Hoffer D, Asan E, Drenckhan D (1999). Chemosensory perception in the gut. *News Physiol Sci*; 14:18-23. https://doi.org/10.1152/physiologyonline.1999.14.1 .18
- [54] Psichas A, Reimann F, Gribble FM (2015). Gut chemosensing mechanisms. J Clin Invest; 125(3):908-917. https://doi.org/10.1172/JCI76309
- [55] Rozengurt N, Wu SV, Chen MC, Huang C, Sternini C, Rozengurt E (2006). Colocalization of the alphasubunit of gustducin with PYY and GLP-1 in L cells of human colon. Am J Physiol Gastrointest Liver Physiol; 291(5):G792-G802. https://doi.org/10.1152/ajpgi.00074.2006
- [56] Margolskee RF, Jane D, Zaza K, Kieron SH, Salmon, Ilegems E, et al (2007). T1R3 and gustducin in gut sense sugars to regulate expression of Na⁺-glucose cotransporter 1. *Proc Natl Acad Sci USA*; 104(38):15075-15080. https://doi.org/10.1073/pnas.0706678104
- [57] Jang HJ, Kokrashvili Z, Theodorakis MJ, Carlson OD, Kim BJ, Zhou J, et al (2007). Gut-expressed gustducin and taste receptors regulate secretion of glucagon-like peptide-1. *Proc Natl Acad Sci USA*; 104(38):15069-15074.
- [58] Sutherland, K, Young RL, Cooper NJ, Horowitz M, Blackshaw LA (2007). Phenotypic characterization of taste cells of the mouse small intestine. Am J Physiol Gastrointest Liver Physiol; 292:G1420– G1428. https://doi.org/10.1152/ajpgi.00504.2006
- [59] Raybould HE (2010). Gut chemosensing: interactions between gut endocrine cells and visceral afferents. Autonomic neuroscience: basic & clinical; 153(1-2): 41–46. https://doi.org/10.1016/j.autneu.2009.07.007
- [60] Petersen KH, Lohse J, Ramsgaard L (2018). Automated sequential chromogenic IHC double staining with two HRP substrates. *PLOS ONE*; 13(11):e0207867. https://doi.org/10.1371/journal.pone.0207867
- [61] Chen X, Cho DB, Yang PC (2010). Double staining immunohistochemistry. N Am J Med Sci; 2(5):241-245. https://doi.org/10.4297/najms.2010.2241
- [62] Umar S (2010). Intestinal stem cells. Curr gastroenterol rep; 12(5):340–348. https://doi.org/10.1007/s11894-010-0130-3
- [63] Demitrack ES, Samuelson LC (2016). Notch regulation of gastrointestinal stem cells. *J Physiol*; 594(17):4791-4803. https://doi.org/10.1113/JP271667
- [64] May CL, Kaestner KH (2010). Gut Endocrine Cell Development. *Mol Cell Endocrinol*; 323(1):70-75. https://doi.org/10.1016/j.mce.2009.12.009

- [65] Artavanis TS, Rand MD, Lake RJ (1999). Notch signaling: cell fate control and signal integration in development. *Science*; 284:770-776. https://doi.org/10.1126/science.284.5415.770
- [66] Gaiano N, Nye JS, Fishell G (2000). Radial glial identity is promoted by Notch 1 signaling in the murine forebrain. *Neuron*; 26:395-404. https://doi.org/10.1016/s0896-6273(00)81172-1
- [67] Latorre R, Steinini C, Giorgio RD, Meerveld GV (2016). Enteroendocrine Cells: A Review of their role in Brain-Gut communication. *Neurogastoenterol Motil*; 28(5):620-630. https://doi.org/10.1111/nmo.12754
- [68] Mayer EA (2011). Gut feelings: the emerging biology of gut-brain communication. Nat Rev Neurosci; 2(8):10. https://doi.org/10.1038/nrn3071
- [69] Dockray GJ (2014). Gastrointestinal hormones and the dialogue between gut and brain. J. Physiol; 14:2927-2941. https://doi.org/10.1113/jphysiol.2014.270850
- [70] Rehfeld JF (1978). Immunochemical studies on cholecystokinin. II. Distribution and molecular heterogeneity in the central nervous system and small intestine of man and hog. J Biol Chem; 253:4022–4030.
- [71] Dockray GJ (1976). Immunochemical evidence of cholecystokinin-like peptides in brain. *Nature*; 264:568–570. https://doi.org/10.1038/264568a0
- [72] Innis RB, Snyder SH (1980). Distinct cholecystokinin receptors in brain and pancreas. *Proc Natl Acad Sci USA*; 77:6917–6921. https://doi.org/10.1073/pnas.77.11.6917
- [73] Yu YY, Kirschke CP, Huang L (2007). Immunohistochemical analysis of ZnT1, 4, 5, 6, and 7 in the mouse gastrointestinal tract. *J Histochem Cytochem*; 55(3):223-234. https://doi.org/10.1369/jhc.6A7032.2006
- [74] Kolachala VL, Sesikeran B, Nair KM (2007). Evidence for a sequential transfer of iron amongst ferritin, transferrin and transferrin receptor during duodenal absorption of iron in rat and human. *World J Gastroenterol*; 13(7):1042–1052. https://doi.org/10.3748/wjg.v13.i7.1042

- [75] Anderson GJ, Powell LW, June W. Halliday JW (1990). Transferrin receptor distribution and regulation in the rat small intestine: Effect of iron stores and erythropoiesis. *Gastroenterology*; 98(3):576-585. https://doi.org/10.1016/0016-5085(90)90276-7
- [76] Neutra MR (1998). Current concepts in mucosal immunity. Role of M cells in transpithelial transport of antigens and pathogens to the mucosal immune system. *Am J Physio*; 274:G785-G791. https://doi.org/10.1152/ajpgi.1998.274.5.G785
- [77] Jepson MA, Clark MA (1998). Studying M cells and their role in infection. *Trends Microbiol*; 6:359-365. https://doi.org/10.1016/s0966-842x(98)01337-7
- [78] Nicoletti C (2000). Unsolved mysteries of intestinal M cells. *Gut*; 47:735-739. https://doi.org/10.1136/gut.47.5.735
- [79] Dillon A, David DL (2019). M Cells: Intelligent Engineering of Mucosal Immune Surveillance. *Front Immunol*; 10:1499. https://doi.org/10.3389/fimmu.2019.01499
- [80] Rieger J, Janczyk P, Hünigen H, Plendl J (2015). Enhancement of immunohistochemical detection of Salmonella in tissues of experimentally infected pigs. *Eur J Histochem*; 59(3):2516. https://doi.org/10.4081/ejh.2015.2516
- [81] Wong HH, Chu P (2012). Immunohistochemical features of the gastrointestinal tract tumors. J Gastroinstest Oncol; 3(3):262-284. https://doi.org/10.3978/j.issn.2078-6891.2012.019
- [82] Nanassy J, Demellawy DE (2017). Review of current applications of immunohistochemistry in pediatric nonneoplastic gastrointestinal, hepatobiliary and pancreatic lesions. *Anal Chem Insights*; 12:1-11. https://doi.org/10.1177/1177390117690140
- [83] Liu C, Ghayouri M, Brown IS (2020). Immunohistochemistry and special stains in gastrointestinal pathology practice. *Diagnostic Histopathology*; 26(1):22-32. https://doi.org/10.1016/j.mpdhp.2019.10.010
- [84] Leong AS, Wright J (1987). The contribution of immunohistochemical staining in tumor diagnosis. *Histopathol*; 11:1295-1305.